

Compressed Diploma of **Fetal Medicine**



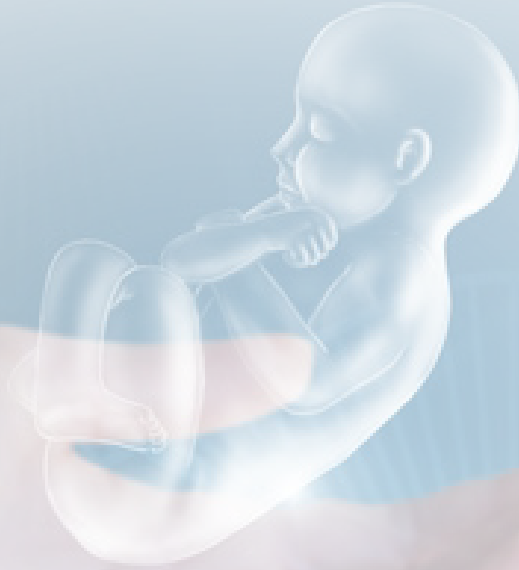

ASFMS

الجمعية العربية لطب و جراحة الجنين

 [asfmsorg](https://www.facebook.com/asfmsorg)

Where **Success** Begins.....



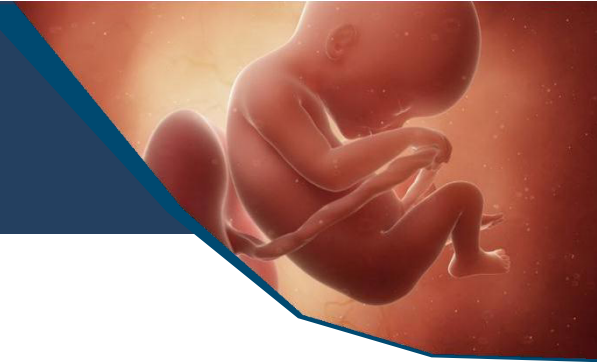

Topics

1. 3D Ultrasound In Obstetrics: How Does It Work & How to Obtain Your Images?
2. The Fetal Central Nervous System.
3. The Fetal Face.
4. Fetal lung
5. Fetal GIT
6. Fetal kidneys
7. Fetal skeletal system
8. Fetal Heart
9. Placenta ,amniotic fluid
10. Optimization of your Doppler examination.
11. Umbilical Artery Doppler & Uterine Artery Doppler.
12. Integrated management of IUGR.
13. Rh incompatibility and MCA Doppler
14. How to prepare for Gyn. Ultrasound.
15. Uterus ultrasound.
16. Ultrasound of Adnexal mass.
17. Cervical assessment and prediction of preterm labor
18. Ultrasound and infertility.



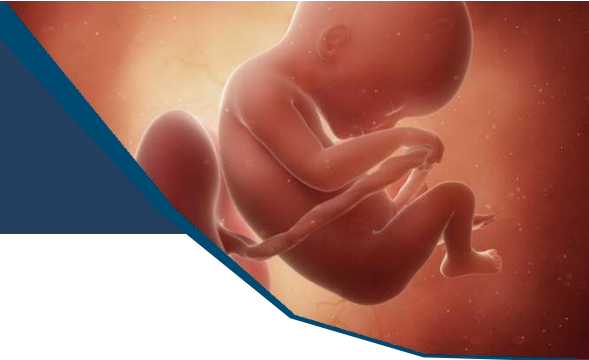

Practical Training Fetal Anatomy & Abnormalities

1. Cross Movement
2. AFI, MVP.
3. Placenta, Position Related to Cervix, Signs of Adherence.
4. Trans Thalamic View.
5. Trans Ventricular View.
6. Trans Cerebellar View.
7. BPD.
8. HC.
9. TCD.
10. Post Horn of Lateral Ventricles
11. Measures of Brain Hemisphere.
12. CM.
13. Face Profile.
14. Coronal View of The Face.
15. Axial View of The Face.
16. Vertebral Column Saggital View.
17. Vertebral Column Transverse View.
18. Vertebral Column Coronal View
19. AC.
20. Kidneys Transverse View.
21. Kidneys Saggital.



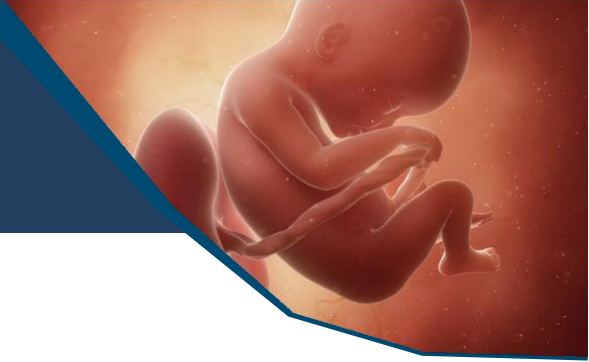

22. Insertion of Umbilical Cord.
23. 3 Vessels of Umbilical Cord.
24. Urinary Bladder.
25. Femur Rt & Lt.
26. Humerus.
27. Leg: Tibia & Fibula Rt & Lt.
28. Forearm: Radius & Ulna Rt & Lt.
29. Hand & Counting Fingers.
30. Foot & It's Angle to Leg.
31. Gender

Practical Training Fetal DOPPLER / 3D& 4D

1. Doppler Physics (PRF, Angle, Base Line).
2. Doppler Indices (PI, RI, S/D, CPR & PSV).
3. Umbilical A. Doppler.
4. Middle Cerebral A. Doppler.
5. Uterine A. Doppler.
6. Ductus Venosus.
7. Orthogonal Planes, Multiplanner Mode, Rendering, Surface. Mode, Maximum Mode & Minimum Mode.
8. VCI, Omni View.
9. Tomographic Mode.
10. Magicut.



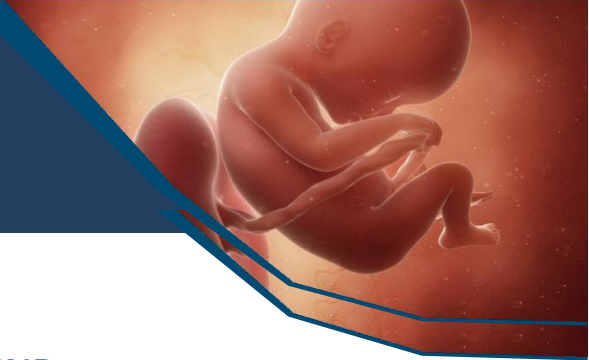

Practical training GYNECOLOGICAL ULTRASOUND

1. Uterus (Length, Anteroposterior, Transverse). Identification of Endometrium, Myometrium & Parametrium.
2. Cervical Length.
3. Endometrial Thickness.
4. Recognize and Evaluation of Common Endometrial & Myometrial Pathology.
5. Ovarian Volume (Length, Height, Width).
6. Folliculometry & Sonohystography.
7. Recognize & Evaluate Common Ovarian Pathology.
8. Uterine Artery Doppler.
9. 3D Of Uterus to Differentiate Between Different Uterine Anomalies & Pathologies.
10. Sonohystrography.
11. 4D sonohystrography.



ASFMS

الجمعية العربية لطب و جراحة الجنين

Where **Success** Begins.....

Contact US



<http://asfms.org>



00201000108275



73 Qasr Al Aini Street - Cairo - Egypt



www.asfms.org



contact@asfms.org